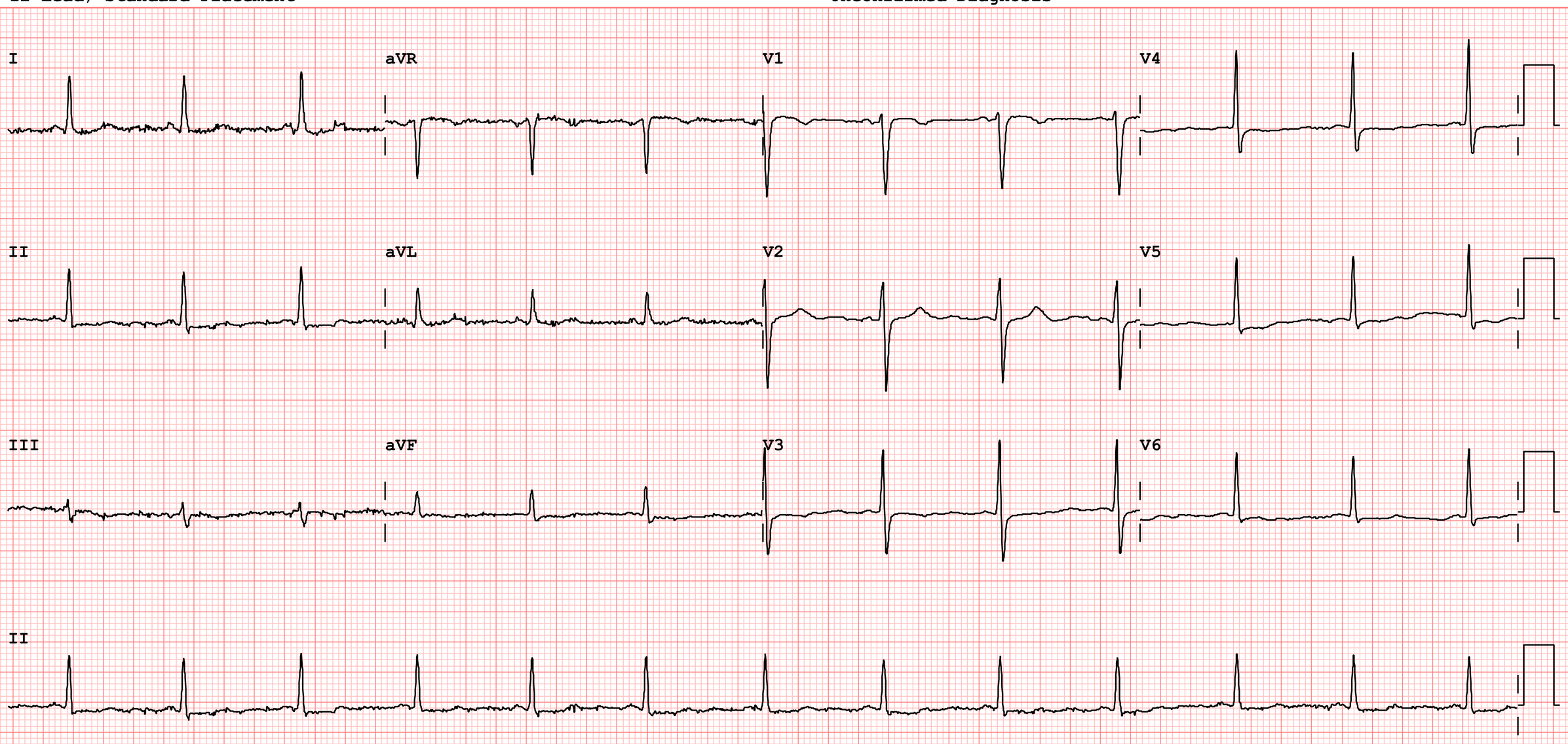
TATIRAJU SUDHARANI 07/09/2020 11:07:49

65 Years Female SRINIVASA HEART CENTRE,HNK,WGL.

Rate	78	. SINUS RHYTHM	normal P axis, V-rate 50- 99
RR	769	. BORDERLINE SHORT PR INTERVAL	PR int <120mS
PR	119	. BORDERLINE REPOLARIZATION ABNORMALITY	ST dep & abnormal T
QRSD	94		
QT	376		
QTcB	429		
QTcF	410		
--AXIS--			
P	10		
QRS	23		
T	-33		

- BORDERLINE ECG -

12 Lead; Standard Placement Unconfirmed Diagnosis



Device: Speed: 25 mm/sec Limb: 10 mm/mV Chest: 10.0 mm/mV F 60~ 0.15-150 Hz 100B CL P?